Erythema Nodosum

Pearls



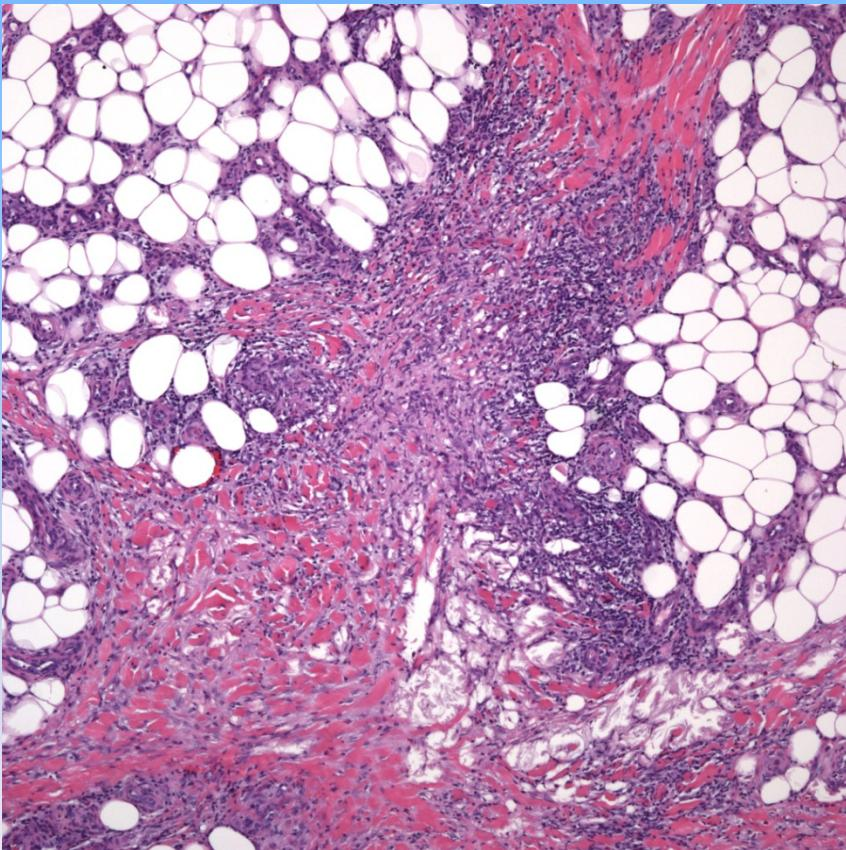

- Predominately septal panniculitis
- Expansion with fibrosis, giant cells, mixed chronic inflammatory cell infiltrate
- No vasculitis
- Consider microbiological special stains-AFB, GMS